



Images in Clinical Medicine



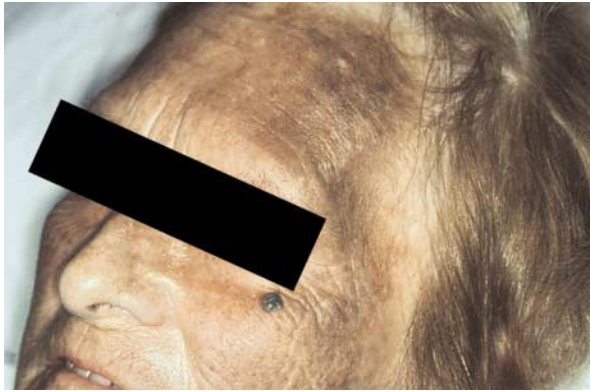

A



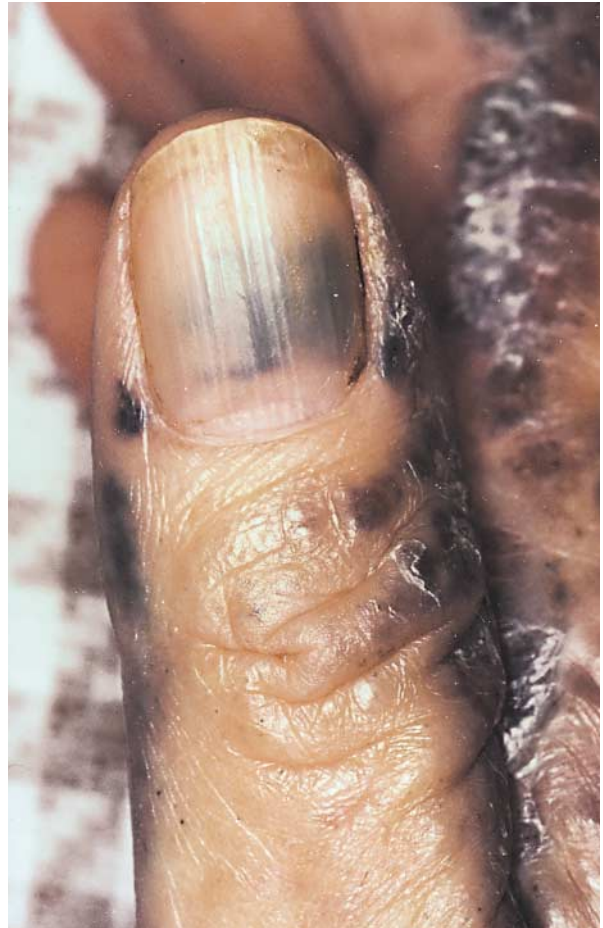

C



B

A Medical Mystery

This 82-year-old woman was referred to a physician. What is the diagnosis?

ARJEN F. NIKKELS, M.D., PH.D.
GÉRALD E. PIÉRARD, M.D., PH.D.
*University of Liège
B-4000 Liège, Belgium*

Editor's note: We invite our readers to offer their opinions by e-mail (mystery@nejm.org) or fax (617-739-9864). We will not be able to acknowledge the receipt of responses. We will publish the diagnosis in the Correspondence section of the May 24, 2001, issue. All replies must be received by April 19, 2001.

Copyright © 2001 Massachusetts Medical Society.