



Images in Clinical Medicine

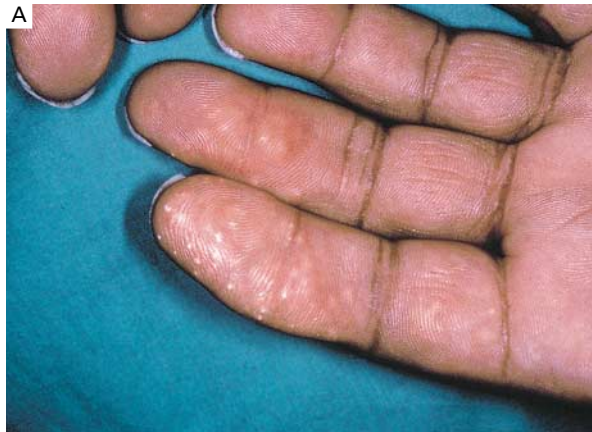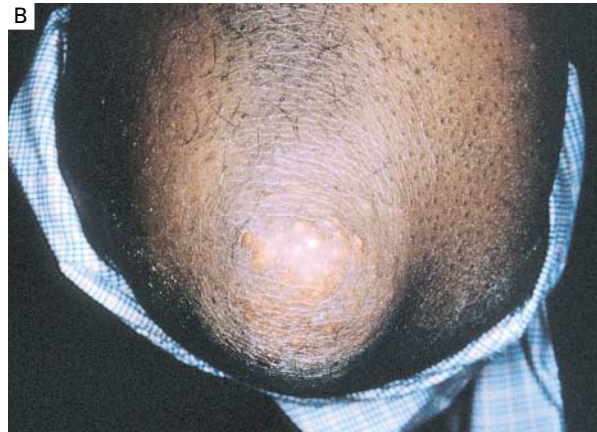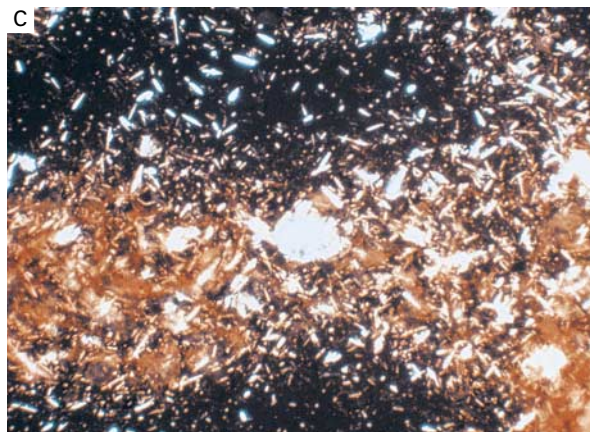

Finger-Pad Tophi

A 57-year-old man presented with a three-month history of cream-yellow papules of 2 to 3 mm on the pulps of his fingers on both hands (Panel A) and on his right elbow (Panel B). Ten months earlier he had undergone bilateral lung transplantation and had since been receiving multiple medications, including cyclosporine and furosemide. The serum uric acid level was 10.2 mg per deciliter (607 μmol per liter). A lesion was scraped with a scalpel with a 15 blade and smeared onto a glass slide. Polarizing microscopy revealed multiple needle-shaped crystals that were bright yellow (Panel C) and were not birefringent. Films of both hands showed soft-tissue swelling and erosive bony changes in the wrists and interphalangeal joints. Treatment with colchicine and allopurinol was started. Three months later, there had been minimal improvement.

KOMAL F. CHOPRA, M.D.
9850 Genesee Ave.
La Jolla, CA 92014

MARC E. GROSSMAN, M.D.
12 Greenridge Ave.
White Plains, NY 10605

Copyright © 2002 Massachusetts Medical Society.

1714 • N Engl J Med, Vol. 346, No. 22 • May 30, 2002 • www.nejm.org

CORRECTION

Finger-Pad Tophi

Finger-Pad Tophi . The sentence that begins on line 5 of the legend should have ended with the words "*with negative birefringence*" rather than "*and were not birefringent.*" We regret the error.