



Images in Clinical Medicine



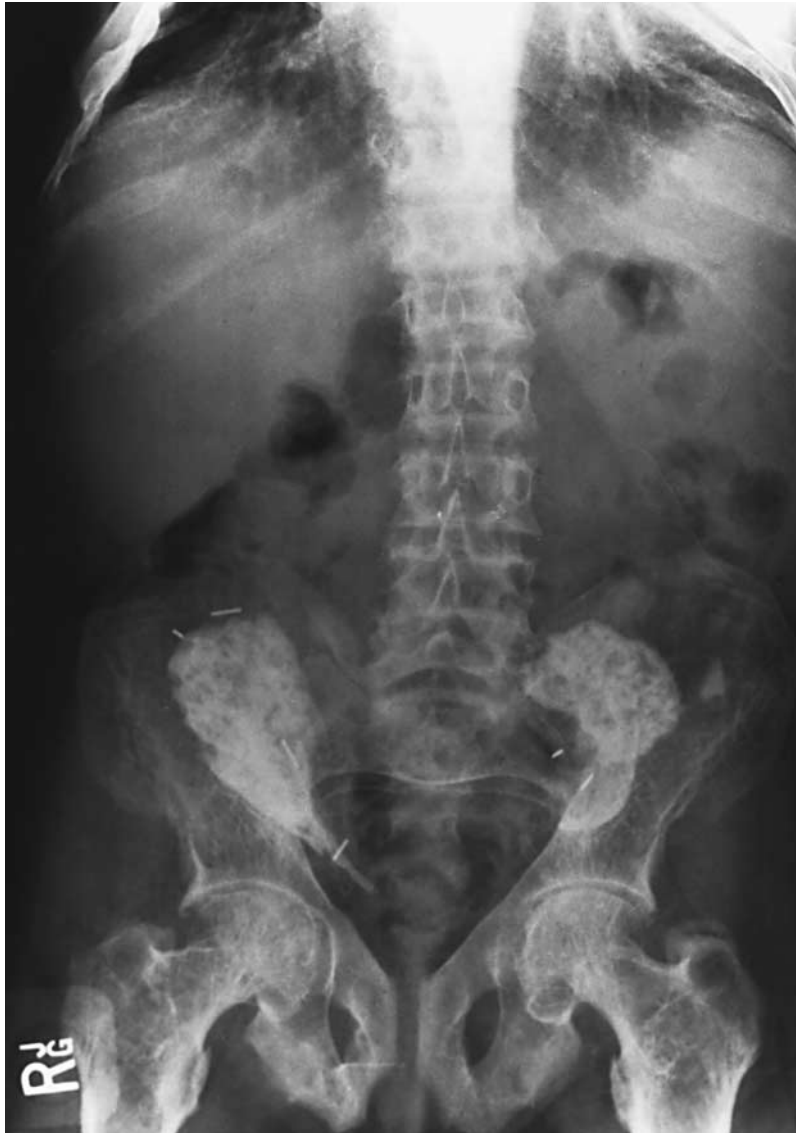

A Medical Mystery

A 34-year-old woman who was receiving dialysis and who had had multiple admissions for uremic pericarditis in the previous few years was evaluated for abdominal pain. What does the abdominal image show?

LESLIE A. KORY, M.D.
Jacobi Medical Center
Bronx, NY 10461

Copyright © 2002 Massachusetts Medical Society.

Editor's note: We invite our readers to offer their opinions by e-mail (mystery@nejm.org) or fax (617-739-9864). We will not be able to acknowledge the receipt of responses. We will publish the diagnosis in the Correspondence section of the September 12, 2002, issue. All replies must be received by August 8, 2002.