

IMAGES IN CLINICAL MEDICINE

A Medical Mystery



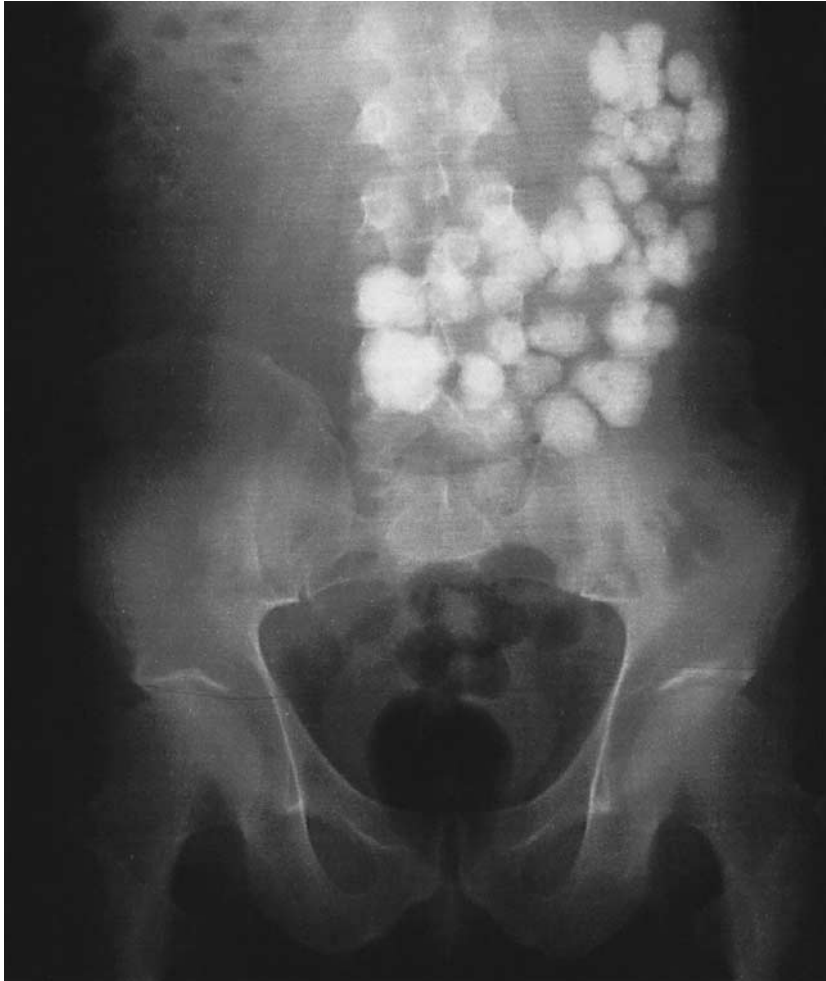

Paul Isenring, M.D., Ph.D.
Gérald Guay, M.D.

Hôtel-Dieu de Québec
Quebec, QC G1R 2J6, Canada

A 55-YEAR-OLD MAN, WHOSE PLAIN ABDOMINAL FILM IS SHOWN HERE, HAD a history of recurrent flank pain. What is the diagnosis?

Editor's note: We invite our readers to offer their opinions by e-mail (mystery@nejm.org) or fax (617-739-9864). We will not be able to acknowledge the receipt of responses. We will publish the diagnosis in the Correspondence section of the February 20, 2003, issue. All replies must be received by January 16, 2003.

Copyright © 2003 Massachusetts Medical Society.

Another Image in Clinical Medicine (Cherwek H, Amundson S. Pulmonary-Artery Aneurysm. *N Engl J Med* 2003;348:e1) has also been published in this issue and can be seen at <http://www.nejm.org>.