

IMAGES IN CLINICAL MEDICINE

Medical Mystery — One Brown Eye and One Blue Eye



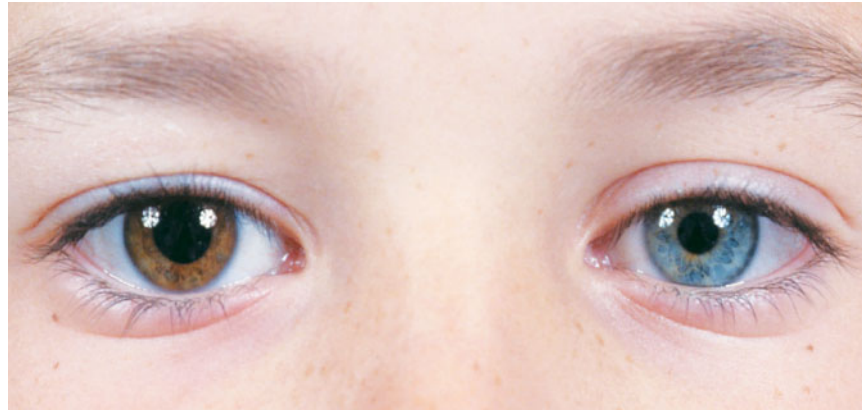

Benjamin Gesundheit, M.D., Ph.D.
Mark Greenberg, M.D.

Hadassah University Hospital
Jerusalem 91120, Israel

A 10-YEAR-OLD BOY HAS A BROWN RIGHT EYE AND A BLUE LEFT EYE, AS well as mild ptosis and miosis of his left eye. What is the condition he had at the age of 10 months?

Editor's note: We invite our readers to submit their answers at www.nejm.org/mystery. We will publish the diagnosis in the Correspondence section of the December 1, 2005, issue and e-mail it to everyone who submits an answer. All answers must be received by October 20, 2005.

Copyright © 2005 Massachusetts Medical Society.