

## BRIEF REPORT

## Role of COL4A1 in Small-Vessel Disease and Hemorrhagic Stroke

Douglas B. Gould, Ph.D., F. Campbell Phalan, B.A., Saskia E. van Mil, M.Sc., John P. Sundberg, Ph.D., Katayoun Vahedi, M.D., Pascale Massin, M.D., Marie Germaine Bousser, M.D., Peter Heutink, Ph.D., Jeffrey H. Miner, Ph.D., Elisabeth Tournier-Lasserre, M.D., and Simon W.M. John, Ph.D.

## SUMMARY

Small-vessel diseases of the brain underlie 20 to 30 percent of ischemic strokes and a larger proportion of intracerebral hemorrhages. In this report, we show that a mutation in the mouse *Col4a1* gene, encoding procollagen type IV  $\alpha 1$ , predisposes both newborn and adult mice to intracerebral hemorrhage. Surgical delivery of mutant mice alleviated birth-associated trauma and hemorrhage. We identified a *COL4A1* mutation in a human family with small-vessel disease. We concluded that mutation of *COL4A1* may cause a spectrum of cerebrovascular phenotypes and that persons with *COL4A1* mutations may be predisposed to hemorrhage, especially after environmental stress.

STROKE IS A LEADING CAUSE OF DEATH AND SERIOUS LONG-TERM DISABILITY in developed nations.<sup>1</sup> Survivors often have a severely diminished quality of life, require long-term care, and are at high risk for recurrence.<sup>1</sup> Intracerebral hemorrhage accounts for 10 to 15 percent of strokes and is a particularly severe form of stroke, with disproportionately high rates of death and long-term disability.<sup>1</sup> Hypertension and amyloid angiopathy are important risk factors associated with intracerebral hemorrhage; other risk factors include vascular malformations, coagulation abnormalities, and the use of sympathomimetic drugs.<sup>2</sup> However, intracerebral hemorrhage often occurs in the absence of a history of known risk factors, indicating that other, unidentified, predisposing factors are present in many patients. Small-penetrating-vessel diseases underlie up to 30 percent of ischemic strokes and a larger proportion of intracerebral hemorrhages. Despite extensive investigation, the causes of small-vessel disease or intracerebral hemorrhage are usually unknown, particularly in younger patients.

We recently identified mutations in a gene encoding type IV collagen  $\alpha 1$  (*COL4A1*), a basement-membrane protein, in mice and in human families with porencephaly.<sup>3,4</sup> Porencephaly developed in less than 20 percent of *Col4a1*-mutant mice. Because all the mutant mice were genetically identical, porencephaly in this model may be caused by an interaction between the mutation and the environment. We proposed that pressure on the head during birth induces hemorrhage and that the degree of pressure insult could determine whether porencephaly ensues. We further hypothesized that mutated *Col4a1* or *COL4A1* could predispose adult mice and people who do not have porencephaly to vascular disease.

In the current investigation, we tested our hypothesis that environmental stress and *Col4a1* mutation conspire to induce hemorrhage. We also investigated the broad-

From the Howard Hughes Medical Institute (D.B.G., F.C.P., S.W.M.J.) and the Jackson Laboratory (D.B.G., F.C.P., J.P.S., S.W.M.J.) — both in Bar Harbor, Me.; the Department of Human Genetics, Section of Medical Genomics, VU University Medical Center, and the Center for Neurogenomics and Cognitive Research, VU University and VU University Medical Center, Amsterdam (S.E.M., P.H.); Service de Neurologie (K.V., M.G.B.) and Service d'Ophtalmologie (P.M.), Assistance Publique des Hôpitaux de Paris, Hôpital Lariboisière, Paris; INSERM Unité 740 and Laboratoire de Génétique, Assistance Publique des Hôpitaux de Paris, Paris (M.G.B., E.T.-L.); the Renal Division, Washington University School of Medicine, St. Louis (J.H.M.); and the Department of Ophthalmology, Tufts University School of Medicine, Boston (S.W.M.J.). Address reprint requests to Dr. John at the Jackson Laboratory, 600 Main St., Bar Harbor, ME 04609, or at swmj@jax.org.

N Engl J Med 2006;354:1489-96.

Copyright © 2006 Massachusetts Medical Society.

er medical importance of COL4A1 in the pathogenesis of hemorrhagic stroke in adults.

## METHODS

### ANIMALS

Experiments were conducted in compliance with the guidelines of the institutional animal care and use committee guidelines. Unless otherwise stated, all mice used in experiments were backcrossed a minimum of eight generations to C57BL/6J mice and were matched according to age and strain. To produce CASTB6F1 mice, mutant mice were backcrossed six generations to inbred C57BL/6J mice and the offspring were then crossed to inbred CAST/EiJ mice.

### SURGICAL DELIVERY

Sperm from four mutant mice was used for *in vitro* fertilization of oocytes from C57BL/6J female mice, and embryos were then transferred into FVB/NJ female mice. Thirteen female mice gave birth normally, yielding a cohort of control mice. Pups were delivered by hysterectomy in the case of 16 female mice. Each litter was housed with a single foster mother.

### ADULT SURVIVAL

The age at death was defined in two-month intervals, with the survival percentage calculated by dividing the number of mice that died at a particular age by the total number of mice in the aging experiment. Because mice were removed for various experiments, the total numbers of mice in successively older age groups decreased. The respective total numbers of control and mutant mice retained in each age group were as follows: 2 to 3.9 months, 1026 and 320; 4 to 5.9 months, 640 and 280; 6 to 7.9 months, 131 and 162; 8 to 9.9 months, 107 and 126; 10 to 11.9 months, 105 and 110; 12 to 13.9 months, 92 and 90; 14 to 15.9 months, 65 and 57; 16 to 17.9 months, 47 and 41; 18 to 19.9 months, 35 and 34; and 20 to 27.9 months, 19 and 18.

### HISTOLOGY

For histologic examination of the lungs, the intact trunk was placed in Bouin's fixative at 4°C overnight. Five-micron sections of paraffin-embedded tissues were stained with hematoxylin and eosin. For histologic examination of brain tissue, deeply anesthetized mice (four to five months old)

### Figure 1 (facing page). Hemorrhagic Phenotypes in Mutant Mice.

As shown in Panels A and B, severe perinatal hemorrhage was prevented by surgical delivery. All mutant pups (*Col4a1*<sup>+/Δex40</sup>) born naturally had cerebral hemorrhage visible through the skull and skin (Panel A, arrow). In contrast to naturally born mutant pups, mutant pups that were surgically delivered did not have severe hemorrhage at birth (Panel B). Surgically delivered mutant pups occasionally had very small, faint spots of hemorrhage visible through the skull (but too small to be visible in photographs) — a finding suggesting that pressure *in utero* is sufficient to cause a low level of minor hemorrhage. The rate of death was higher among mutant mice than controls (*Col4a1*<sup>+/+</sup>) (Panel C). As shown in Panels D through K, adult mutant mice had subarachnoid and multifocal recurrent intracerebral hemorrhage. The brains of control mice were always normal (Panel D), but occasionally, mutant mice with sudden onset of overt neurologic signs and severe hemorrhage in the subarachnoid space were observed (Panel E). Close examination of 16 mutant mice without overt neurologic signs showed that all had evidence of intracerebral hemorrhage and that almost all had multiple foci of intracerebral hemorrhage. As shown in Panels G and H, hemosiderin, a sign of past lesions, was almost always observed in the basal ganglia (arrows). At least some fresh hemorrhages (Panel H, arrowheads) were probably due to weak vessels that ruptured under the pressure of transcardial perfusion; they were observed in both the basal ganglia and cortex of some mutant mice but not in 11 control mice. Panels I, J, and K show brain sections stained with Prussian blue, indicating the presence of iron from extravasated red cells in the brain parenchyma. Staining was never observed in sections from eight control mice. In Panel J, lesions in the basal ganglia are indicated by the box; the boxed area is shown at a higher magnification in Panel K. The scale bars represent 2 mm in Panels D through H and 200 μm in Panels I, J, and K.

were transcardially perfused with phosphate-buffered saline, followed by either 4 percent paraformaldehyde or a combination of 0.8 percent paraformaldehyde and 1.2 percent glutaraldehyde in 0.1 M phosphate buffer. Two-millimeter coronal brain slices were examined for gross evidence of intracerebral hemorrhage before being embedded in paraffin and sectioned. Electron microscopy was performed as described previously.<sup>3</sup>

### CLINICAL MEASUREMENTS

Fluorescein angiography<sup>5</sup> and blood-pressure measurement<sup>6</sup> were performed as described previously. Urine was analyzed with use of a Synchron CX



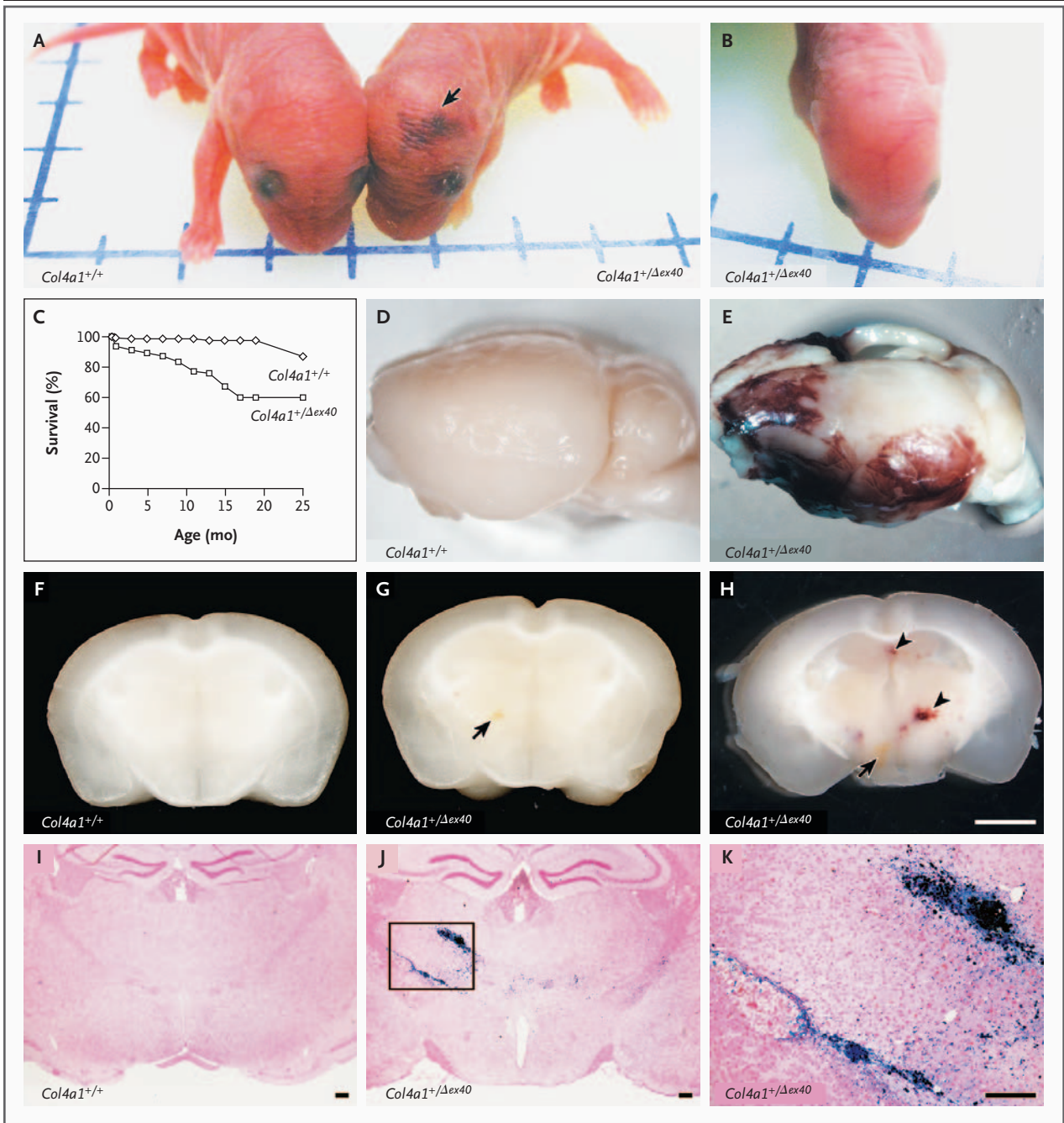

clinical analyzer (Beckman Coulter), according to the manufacturer's protocol.

#### ANALYSIS OF MUTATIONS IN PATIENTS

A detailed clinical report describing a French family has been published previously.<sup>7</sup> Permission for the study was granted by the institutional review

board after written informed consent had been obtained from the patients. Sequence analysis was performed as described previously.<sup>3</sup> Ninety-eight ethnically and geographically matched persons served as controls and were also evaluated for the presence of mutations by direct sequence analysis.

## RESULTS

**INTERACTION OF TRAUMA AND MUTATION AS A CAUSE OF CEREBRAL HEMORRHAGE**

All heterozygous (*Col4a1*<sup>+/ $\Delta$ ex40</sup>) mutant pups have cerebral hemorrhage, and approximately 50 percent die on the day of birth.<sup>3</sup> Thus, the *Col4a1* mutation may predispose mice to vascular fragility and act in concert with birth trauma to cause cerebral hemorrhage. To test this possibility, we compared the presence or absence and degree of hemorrhage in pups born naturally with those observed in pups delivered surgically. All naturally born mutant pups had obvious hemorrhages, which were considered severe in most cases (14 of 20) (Fig. 1A). In contrast, surgical delivery of mutant pups had a profound effect (Fig. 1B): none of 26 surgically delivered mutant pups had severe hemorrhage ( $P < 0.001$  by the chi-square test). This finding indicates that *Col4a1* mutations can weaken vessels and confer substantially increased susceptibility to stress-induced hemorrhage.

**RESPIRATORY DEFECTS IN MUTANT MICE**

Although surgical delivery prevented cerebral hemorrhage, it did not prevent perinatal death. Unexpectedly, the viability of surgically delivered mutant pups was less than that of mutant pups born naturally (see the Supplementary Appendix, available with the full text of this article at [www.nejm.org](http://www.nejm.org)). Newborn mutant pups were often cyanotic and in respiratory distress. As compared with wild-type pups, which had expanded lungs and open alveoli, the mutant pups had compact lungs, with few or no terminal air spaces visible (see Fig. S1 of the Supplementary Appendix). This finding suggests that respiratory defects contribute to perinatal mortality.

**CEREBRAL HEMORRHAGE DUE TO COL4A1 MUTATION IN ADULT MICE**

In addition to perinatal effects, adult mutant mice may have weakened vasculature that predisposes them to later-onset cerebral hemorrhage. To evaluate this possibility, we allowed the mice to age and found that the rate of death was higher among the mutant mice than among their control littermates (Fig. 1C). Some adult mutant mice had sudden overt neurologic deficits, including seizures and hemiparesis. On examination, these mice, but not control mice, often had subarachnoid hemorrhage (Fig. 1E). We therefore concluded

that *Col4a1* mutation predisposes adult mice to hemorrhagic stroke.

The frequency of hemorrhagic episodes in these mice may be greater than the frequency of clinical manifestations of stroke. To identify clinically silent intracerebral hemorrhage, we examined the brains of mice with no obvious neurologic abnormalities. All the mutant mice, but none of the wild-type mice, had intracerebral hemorrhage (Fig. 1F through 1K). At three months of age (at which time intracerebral hemorrhage was observed in the mutant mice), mutant and wild-type mice had virtually identical blood pressures and heart rates (Fig. S2 of the Supplementary Appendix). Our data indicate that mutant vessels are weak enough to rupture, even in the absence of hypertension.

**PREDOMINANCE OF RECURRENT ADULT HEMORRHAGE IN THE BASAL GANGLIA**

The presence of hemorrhages at different stages of repair clearly indicates that mutant mice are predisposed to spontaneous, multifocal cerebral hemorrhage as adults. In some cases, mice had multiple fresh hemorrhages (Fig. 1H), some of which were probably induced by artificially elevated intravascular pressure during perfusion before the tissue was harvested. The spontaneous cerebral hemorrhages tended to occur in specific locations. Hemosiderin was almost always observed in the basal ganglia in adult mice (Fig. 1G, 1H, 1J, and 1K). Of the 23 lesions with hemosiderin or fibrosis that were identified, 22 were in the basal ganglia and only 1 was in the cortex.

**VASCULAR DEFECTS AT SITES OTHER THAN THE BRAIN**

In addition to having multifocal recurrent hemorrhage, mutant mice had other phenotypes that occur in some families with small-vessel disease.<sup>7-9</sup> These phenotypes include retinal vascular tortuosity, defects in the glomerular basement membrane, and microalbuminuria (Fig. 2, and the Supplementary Appendix). Vascular tortuosity was evident solely in mice with the C57BL/6J genetic background (Fig. 2, and the Supplementary Appendix).

**SMALL-VESSEL DISEASE DUE TO COL4A1 MUTATIONS IN MICE AND HUMANS**

The phenotypic similarities between *Col4a1*-mutant mice and a French family with small-vessel dis-

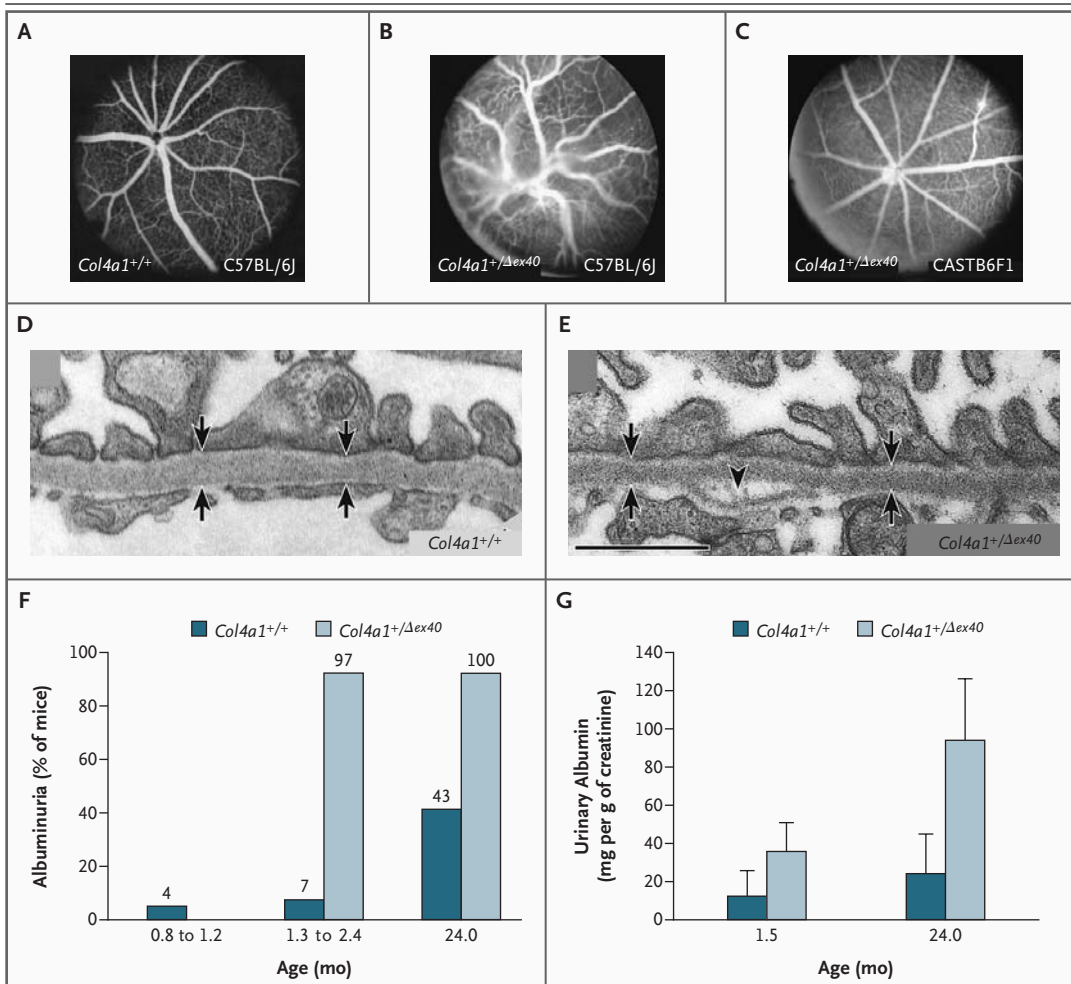

**Figure 2. Abnormalities of the Retinal and Renal Vasculature.**

Fluorescein angiography in control mice (Panel A) and *Col4a1*-mutant mice (Panel B) with the C57BL/6J genetic background revealed abnormal patterning of the retinal vasculature in mutant mice alone. Mutant retinal vessels were highly tortuous, with more frequent branching than control vessels. As shown in Panel C, retinal vascular tortuosity was affected by the genetic background; the retinal vasculature of mutant CASTB6F1 mice had an essentially normal appearance. Transmission electron microscopy of the glomerular basement membrane (between arrows) from control mice (Panel D) and mutant mice (Panel E) at three months of age revealed focal disruptions (arrowhead) of the glomerular basement membrane in mutant mice alone (images are representative of three experiments). The scale bar in Panel E represents 0.25  $\mu\text{m}$ . Renal function was analyzed by measurement of urinary albumin levels (Panel F). Although none of 12 mutant mice up to 1.2 months of age had any detectable urinary albumin, 36 of 37 mutant mice between 1.3 and 2.4 months of age and 8 of 8 mutant mice that were 24 months of age had detectable urinary albumin. Albumin was detected in 1 of 23 control mice, 2 of 28 control mice, and 3 of 7 control mice, respectively, at those ages. To determine the severity of the albuminuria and whether the severity increased over time, the urinary albumin was quantitated and standardized to the level of urinary creatinine in young mice (nine control and six mutant) and old mice (seven control and eight mutant) (Panel G). The level of albuminuria was marginally elevated in mutant mice at two years of age, but this difference was not significant ( $P=0.07$  by the *t*-test). The T bars represent standard errors.

ease (Fig. 3A) prompted us to assess the family for *COL4A1* mutations. All six affected members of this family had retinal arteriolar tortuosity (Fig. 3B), including one member with retinal hemorrhage. In addition, two of the genotypically affect-

ed persons had infantile hemiparesis, and three had migraine with aura. Neuroimaging showed diffuse leukoencephalopathy associated with dilated perivascular spaces in all the affected family members (Fig. 3C). Microbleeds in several ar-



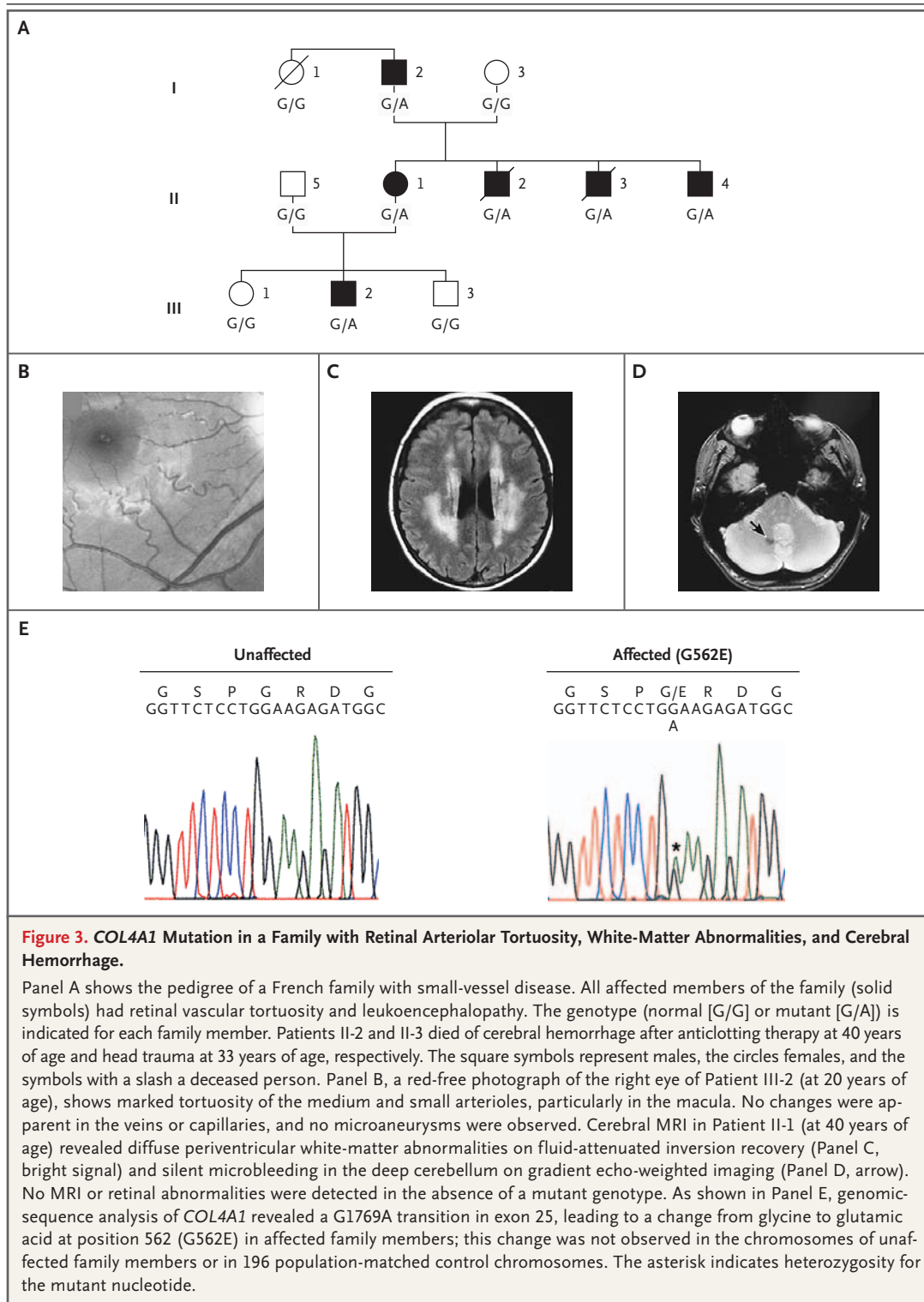

**Figure 3. COL4A1 Mutation in a Family with Retinal Arteriolar Tortuosity, White-Matter Abnormalities, and Cerebral Hemorrhage.**

Panel A shows the pedigree of a French family with small-vessel disease. All affected members of the family (solid symbols) had retinal vascular tortuosity and leukoencephalopathy. The genotype (normal [G/G] or mutant [G/A]) is indicated for each family member. Patients II-2 and II-3 died of cerebral hemorrhage after anticlotting therapy at 40 years of age and head trauma at 33 years of age, respectively. The square symbols represent males, the circles females, and the symbols with a slash a deceased person. Panel B, a red-free photograph of the right eye of Patient III-2 (at 20 years of age), shows marked tortuosity of the medium and small arterioles, particularly in the macula. No changes were apparent in the veins or capillaries, and no microaneurysms were observed. Cerebral MRI in Patient II-1 (at 40 years of age) revealed diffuse periventricular white-matter abnormalities on fluid-attenuated inversion recovery (Panel C, bright signal) and silent microbleeding in the deep cerebellum on gradient echo-weighted imaging (Panel D, arrow). No MRI or retinal abnormalities were detected in the absence of a mutant genotype. As shown in Panel E, genomic-sequence analysis of *COL4A1* revealed a G1769A transition in exon 25, leading to a change from glycine to glutamic acid at position 562 (G562E) in affected family members; this change was not observed in the chromosomes of unaffected family members or in 196 population-matched control chromosomes. The asterisk indicates heterozygosity for the mutant nucleotide.

eas were observed on magnetic resonance imaging (MRI) of the brain (Fig. 3D), suggesting involvement of the cerebral vasculature in this family. Two members of the family had a fatal intracerebral hemorrhage. One died after cerebral trauma, and a second had a fatal intracerebral hemorrhage while receiving anticoagulant therapy. Sequence analysis revealed a G1769A transi-

tion in exon 25 of *COL4A1* that segregated with the disease and that was not observed in 196 chromosomes from unaffected French persons (Fig. 3E). The mutation changed the glycine residue at position 562 to glutamic acid (G562E) within the triple-helix domain of the protein. Glycine residues are highly conserved within the triple-helix domain of collagen type IV  $\alpha 1$ , and mutations in codons encoding glycine are pathogenic in multiple species.<sup>3,4,10</sup>

#### DISCUSSION

We have shown that a semidominant mutation in the mouse *Col4a1* gene confers a genetic predisposition to environmental-stress-induced hemorrhage and adult-onset stroke. Furthermore, this genetic predisposition extends beyond hemorrhagic stroke to include retinal and renal vascular defects and white-matter abnormalities. In both humans and mice, there was considerable phenotypic variability; intracerebral hemorrhages ranged from being clinically silent to fatal. Our data suggest that this form of hemorrhagic stroke reflects a strong gene–environment interaction.

Compromised cerebral vasculature in *Col4a1* mutants leads to hemorrhagic stroke, especially in the context of trauma. Birth trauma is a major factor contributing to perinatal hemorrhage in mice with mutations in *Col4a1*. By alleviating this trauma, hemorrhage was dramatically reduced. The risk did not end at birth, however: adult mice also had cerebral hemorrhage. Consistent with this observation was the death from hemorrhage after accidental head trauma of a person with a *COL4A1* mutation. These data suggest that in persons with *COL4A1* mutations, trauma at birth and during adulthood is a stronger risk factor for intracerebral hemorrhage than it is in persons without these mutations. Persons with such mutations are probably sensitized to other risk factors for cerebral hemorrhage, such as hypertension or exercise-induced stress. A second member of the family described in this report had a fatal cerebral hemorrhage while receiving anticoagulant medication, suggesting that anticoagulant use exacerbates the risk associated with *COL4A1* mutations.

The phenotype resulting from mutated *Col4a1* varies among mice with different genetic backgrounds. Similarly, affected patients in the family described here had retinal vascular tortuosity, whereas previously described families with *COL4A1*

mutations did not.<sup>3,4</sup> Some members of families with porencephaly have only hemorrhagic stroke,<sup>11</sup> and some patients known to have *COL4A1* mutations have only white-matter abnormalities on MRI.<sup>7,11</sup> These data suggest that any of the phenotypes we have observed could be present as isolated features in a family or an individual patient. The specific phenotype in any single patient probably depends on a combination of factors, including the specific mutant allele, other genetic interactions, and environmental influences.

The location of intracerebral hemorrhage (namely, in the region of small penetrating vessels that supply the basal ganglia) in mutant mice is coincident with that in approximately 75 percent of patients with intracerebral hemorrhage. Thus, unlike other forms of hemorrhagic stroke that are caused by mutation of a single gene (cerebral amyloid angiopathy or cerebral cavernous malformations), intracerebral hemorrhage caused by a *Col4a1* mutation is reminiscent of intracerebral hemorrhage in small-penetrating-vessel disease. The presence of a collagen type IV  $\alpha 1$  mutation compromises the vascular basement membrane and weakens the vessel. Without neuropathological material showing that hemorrhages in our patients arise from these small vessels or that the vessels give rise to the microaneurysms that characterize typical hypertensive hemorrhages, we cannot judge the extent of similarity between the vascular changes due to *COL4A1* mutations and those that arise spontaneously or with hypertension. Nonetheless, we hypothesize that the changes in the basement membrane caused by the mutations may explain the predominance of lesions in the basal ganglia. Microvasculature devoid of supporting cells and branching at large angles would be highly susceptible to hemorrhage. Lenticulostriate vessels, small penetrating vessels that supply the basal ganglia and branch off their parent vessels at right angles, creating a point of increased stress, meet the susceptibility criteria. The majority of hemorrhages in humans appear to involve the lenticulostriate vessels. Taken together, the location of hemorrhages in the basal ganglia and the identification of *COL4A1* mutations in patients with intracerebral hemorrhage in the absence of other defects provide support for the need for an evaluation of *COL4A1* alleles as risk factors for cerebral small-vessel disease and intracerebral hemorrhage in humans.

As multifactorial diseases, small-vessel diseases and intracerebral hemorrhage are expected to have genetic contributions from multiple genes. On the basis of our results with *COL4A1*, we propose that alleles of other basement membrane genes, such as those encoding the other collagens, the laminins, nidogen, and perlecan, could also genetically predispose persons to small-vessel disease and intracerebral hemorrhage. Our data support the possibility that *LAMB2* may underlie hereditary endotheliopathy, retinopathy, nephropathy, and stroke with linkage to chromosome 3p21.<sup>12</sup> Our findings suggest that prevention of birth trauma (cesarean delivery) and adult trauma and avoidance of risk factors for bleeding may decrease the risk of hemorrhagic stroke in patients with mutated *COL4A1*.

Supported by a fellowship from the Focus on Stroke Program of the Canadian Stroke Network (to Dr. Gould), by the Centre for Medical Systems Biology in the Netherlands (Dr. Heutink), a grant (DK064687) from the National Institutes of Health, an Established Investigator Award from the American Heart Association (to Dr. Miner), and a grant (EY117211) from the National Institutes of Health (to Dr. John). Scientific services were subsidized by a grant (CA34196) from the National Institutes of Health. Dr. John is an Investigator of the Howard Hughes Medical Institute.

No potential conflict of interest relevant to this article was reported.

We are indebted to the family for their participation; to M. Boukobza for providing the brain imaging; to J. Maciazek, M. Arnoult, and A. Blécon for their help in genotyping the patients; to R. Bronson, R. Libby, B. Brunken, and R. Smith for helpful discussions; to R. Burgess, G. Cox, T. Gridley, and J. Marchant for critical review of the manuscript; to J. Kulik, R. Taft, and the Jackson Laboratory Reproductive Services for assistance with hysterectomy experiments; and to J. Torrance for work on the figures.

#### REFERENCES

- Heart disease and stroke statistics — 2005 update. Dallas: American Heart Association, 2005.
- Kase CS, Mohr JP, Caplan LR. Intracerebral hemorrhage. In: Barnett HJM, Mohr JP, Stein BM, Yatsu FM, eds. Stroke: pathophysiology, diagnosis, and management. 3rd ed. Philadelphia: W.B. Saunders, 1998:649-700.
- Gould DB, Phalan FC, Breedveld GJ, et al. Mutations in *Col4a1* cause perinatal cerebral hemorrhage and porencephaly. *Science* 2005;308:1167-71.
- Breedveld G, de Coo RF, Lequin MH, et al. Novel mutations in three families confirm a major role of *COL4A1* in hereditary porencephaly. *J Med Genet* (in press).
- Hawes NL, Smith RS, Chang B, Davison M, Heckenlively JR, John SW. Mouse fundus photography and angiography: a catalogue of normal and mutant phenotypes. *Mol Vis* 1999;5:22.
- Sugiyama F, Churchill GA, Li R, et al. QTL associated with blood pressure, heart rate, and heart weight in CBA/CaJ and BALB/cJ mice. *Physiol Genomics* 2002;10:5-12.
- Vahedi K, Massin P, Guichard JP, et al. Hereditary infantile hemiparesis, retinal arteriolar tortuosity, and leukoencephalopathy. *Neurology* 2003;60:57-63.
- Jen J, Cohen AH, Yue Q, et al. Hereditary endotheliopathy with retinopathy, nephropathy, and stroke (HERNS). *Neurology* 1997;49:1322-30.
- Plaisier E, Alamowitch S, Gribouval O, et al. Autosomal-dominant familial hematuria with retinal arteriolar tortuosity and contractures: a novel syndrome. *Kidney Int* 2005;67:2354-60.
- Gupta MC, Graham PL, Kramer JM. Characterization of alpha1(IV) collagen mutations in *Caenorhabditis elegans* and the effects of alpha1 and alpha2(IV) mutations on type IV collagen distribution. *J Cell Biol* 1997;137:1185-96.
- Mancini GM, de Coo IF, Lequin MH, Arts WF. Hereditary porencephaly: clinical and MRI findings in two Dutch families. *Eur J Paediatr Neurol* 2004;8:45-54.
- Ophoff RA, DeYoung J, Service SK, et al. Hereditary vascular retinopathy, cerebrotretinal vasculopathy, and hereditary endotheliopathy with retinopathy, nephropathy, and stroke map to a single locus on chromosome 3p21.1-p21.3. *Am J Hum Genet* 2001;69:447-53.

Copyright © 2006 Massachusetts Medical Society.