

IMAGES IN CLINICAL MEDICINE

A Medical Mystery: Abnormal Chest X-Ray Film

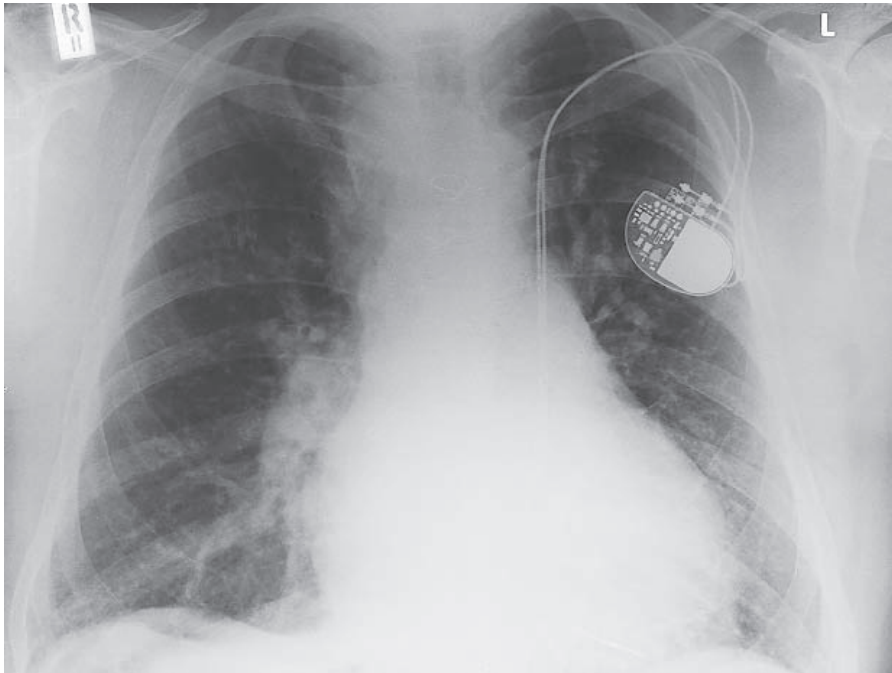

A 73-YEAR-OLD MAN WITH A PREVIOUS HISTORY OF HYPERTENSION AND diabetes mellitus had undergone aortic-valve replacement for aortic stenosis and received a pacemaker for a junctional rhythm several years earlier. A routine follow-up chest x-ray film raised the possibility of an aortic-arch aneurysm. The pacemaker was functioning properly. What is the diagnosis?

J.R.A. Turkington, F.R.C.R.
E. McAteer, F.R.C.R.

Craigavon Area Hospital
Portadown BT63 5QQ, Northern Ireland,
United Kingdom

Editor's note: We invite our readers to submit their answers at www.nejm.org/mystery. We will publish the diagnosis in the Correspondence section of the September 21, 2006, issue and e-mail it to everyone who submits an answer. All answers must be received by August 9, 2006.

Copyright © 2006 Massachusetts Medical Society.