

IMAGES IN CLINICAL MEDICINE

A Medical Mystery: Epigastric Pain



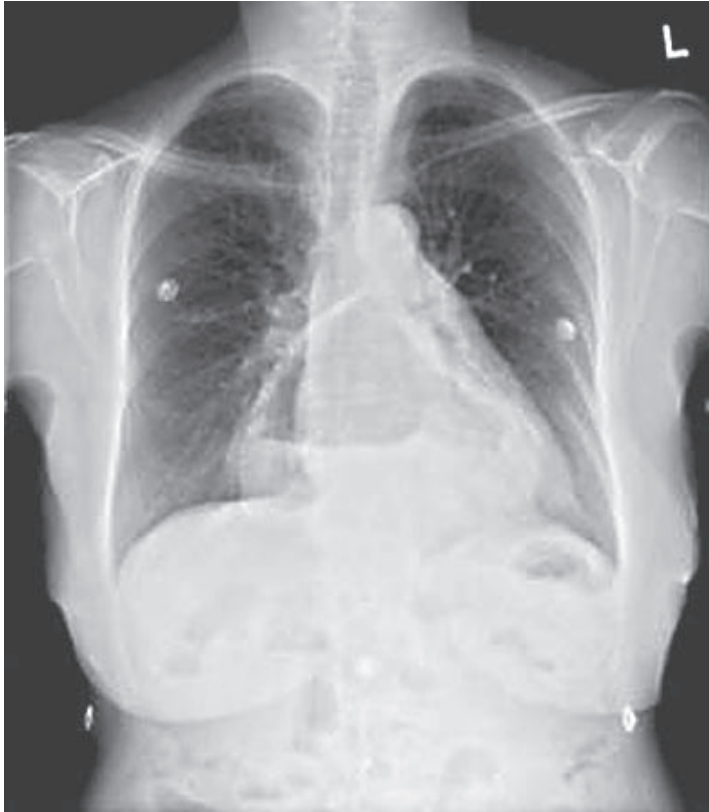

AN 82-YEAR-OLD WOMAN PRESENTED WITH RESPIRATORY SYMPTOMS, AND a chest film was obtained. Six years later, she presented with epigastric pain, nausea, and vomiting. What is the diagnosis?

Editor's note: We invite our readers to submit their answers at www.nejm.org/mystery. We will publish the diagnosis in the Correspondence section of the May 1, 2008, issue and e-mail it to everyone who submits an answer. All answers must be received by March 19, 2008.

Copyright © 2008 Massachusetts Medical Society.

Rangan Murali, M.D.
Bashar M. Attar, M.D., Ph.D.

Cook County—John H. Stroger Hospital
Chicago, IL 60612
bashar_attar@rush.edu

WEB-ONLY IMAGES IN CLINICAL MEDICINE

Click on "Featured Images" at www.nejm.org to see the *Journal's* Web-only Images in Clinical Medicine. The Images are listed (with e page numbers) in the table of contents of the printed *Journal* the week they are published and are compiled on the *Journal's* Web site.